EEG



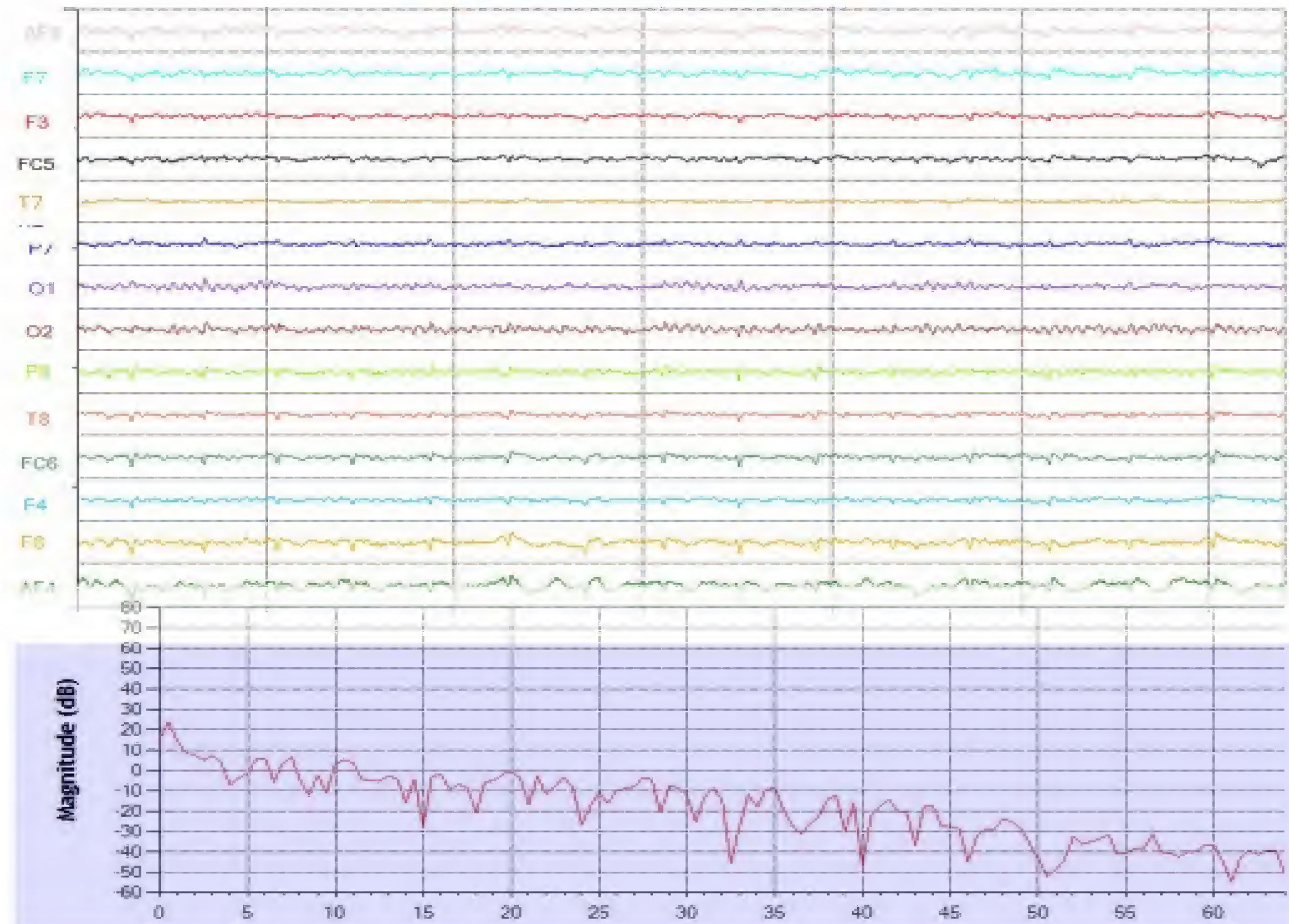

Level IV
electroencephalography:
Reduced alpha wave
Occasional occurrence of wave
low frequency slow.

Mapa Conceptual Copyright
Foundation's Mas i Manjon

<2009>

<http://www.fundacion-dr-jordi-mas.org>

Dr. J. Mas Manjon

